

Twenty years of misdiagnosis of schizophrenia in a patient with Dandy-Walker variant syndrome

João Gama Marques

To cite: Gama Marques J. Twenty years of misdiagnosis of schizophrenia in a patient with Dandy-Walker variant syndrome. *General Psychiatry* 2019;**32**:e100031. doi:10.1136/gpsych-2018-100031

► Prepublication history for this paper are available online. To view these files, please visit the journal online (<http://dx.doi.org/10.1136/gpsych-2018-100031>).

Received 12 November 2018

Revised 17 December 2018

Accepted 18 December 2018

SUMMARY

Various case reports of patients with Dandy-Walker variant syndrome mimicking schizophrenia have been published in the last 20 years, suggesting that this neurodevelopment disorder should be part of the differential diagnosis for every patient with a first episode of psychosis. In this report, it is presented that a patient who was diagnosed and treated as a paranoid schizophrenic for 20 years and had four bone fractures secondary to ataxic gait impairment, before performing a neuroimaging examination that revealed Dandy-Walker variant syndrome.

INTRODUCTION

Dandy-Walker syndrome was described for the first time by Walter Dandy more than a century ago.¹ Forty years later, Arthur Walker reviewed the topic,² and since then both names became associated with this neuropsychiatric eponym.³ Although rare, it is the most common human cerebellar congenital malformation, characterised by hypoplasia of the cerebellar vermis, cystic dilation of the fourth ventricle and an enlarged posterior fossa with upward displacement of the lateral sinuses, tentorium and torcular.⁴ There are descriptions of four anatomically different types of the so-called Dandy-Walker complex: malformation (cerebellar vermis agenesis), variant (cerebellar vermis hypoplasia), mega cisterna magna and posterior fossa arachnoid cyst.⁵ Besides cerebellar ataxic gait and Schmahmann's cerebellar cognitive affective syndrome (impairments in executive functions, visual-spatial processing, linguistic function and affective regulation⁶), all these four different types may be present with virtually any kind of psychiatric symptoms, including psychosis and cognitive deficit.⁷ Various case reports of patients with Dandy-Walker variant syndrome mimicking schizophrenia have been published in the last 20 years,⁸⁻¹⁴ suggesting that this neurodevelopment disorder should be part of the differential diagnosis for every patient with a first episode of psychosis.

CASE DESCRIPTION

A 54-year-old woman with a 20-year paranoid schizophrenia (ICD-9 criteria) history was seen in a communitarian outpatient psychiatric consultation setting for repeated falls. The patient had failed some development milestones in infancy. Nevertheless she completed the fourth grade at school, as an adult, with great difficulty, apparently related to mental retardation. The patient also suffered from hypercholesterolemia and arterial hypertension. The patient had been submitted to four orthopaedic surgical interventions: two left femoral and two right arm Colles' fractures. The first serious falls occurred 5 years before a unique episode of persecutory delusions and the respective neuroleptic treatment. The other three serious falls and respective orthopaedic surgeries were much more recent, and occurred all in a 1-year time span, after an increase of the neuroleptic treatment dose. The patient's actual medication was haloperidol 150 mg monthly intramuscular injection, plus daily oral biperiden 4 mg and venlafaxine 150 mg. For two decades, the patient had been previously on an incredible number of different combinations of anxiolytic, antidepressant, antipsychotic, mood stabiliser and antiepileptic medications. Besides obesity, ataxic gait and characteristic facies with palpebral ptosis, there were no other changes in examination. The patient's mother reported fluctuant clinophilia, irritable mood and impulsive behaviour, but there were no psychotic symptoms. On the patient's clinical records, a completely innocent electroencephalography was found done 20 years ago, after a unique persecutory delusions episode. However, there was no neuroimaging examination at all. Therefore, for the first time in her life, the patient was referred for a CT scan of the brain that revealed mega cisterna magna with cerebellar vermis hypoplasia and that was compatible with Dandy-Walker variant syndrome



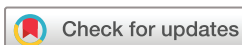

© Author(s) (or their employer(s)) 2019. Re-use permitted under CC BY-NC. No commercial re-use. See rights and permissions. Published by BMJ.

Hospital Júlio de Matos, Centro Hospitalar Psiquiátrico de Lisboa; Clínica Universitária de Psiquiatria e Psicologia Médica, Faculdade de Medicina, Universidade de Lisboa, Lisboa, Portugal

Correspondence to

Dr João Gama Marques;
joaogamamarques@gmail.com

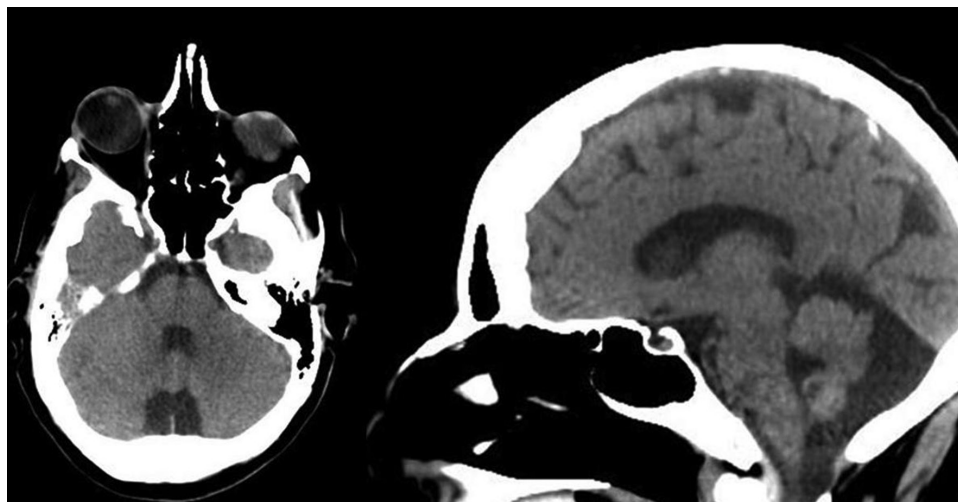

Figure 1 Cerebellar vermis hypoplasia and mega cisterna magna.

(figure 1). Neuropsychological evaluation pointed to moderate dysfunction of verbal, visual and associative memory, suggesting a mild cognitive impairment.

Admitting moderate mental retardation and organic delusional (schizophrenia-like) disorder (ICD-10 criteria), both secondary to Dandy-Walker variant syndrome, we decreased the patient's long-acting antipsychotic injectable dose to haloperidol 100 mg monthly. Psychoeducation was done, regarding diet and exercise. After approximately 4 years of follow-up, the patient had lost a significant amount of weight and suffered no serious falls or psychotic relapse.

DISCUSSION

More than a handful of patients with Dandy-Walker variant syndrome mimicking schizophrenia have already been reported. Usually, these patients are girls, very young at their first psychotic episode, presenting different combinations of psychotic symptoms and cognitive impairment, and may have up to 10 years before the correct diagnosis is arrived at through a simple brain scan (table 1). One could say that there are studies describing brain volume changes in humans taking chronic antipsychotic medication,¹⁵ but we believe that was not the case

Table 1 Dandy-Walker variant syndrome: case reports with schizophrenia-like psychosis

Authors	Age	Gender	Psychiatric symptoms	Time until first brain scan (years)
Turner <i>et al</i> (2001) ⁸	16	Female	Paranoid ideation Incongruous affect	<2
Papazisis <i>et al</i> (2007) ⁹	12	Male	Bizarre delusional ideas Auditory hallucinations Blunted affect Mild mental retardation	<2
Ryan <i>et al</i> (2012) ¹⁰	14	Female	Paranoid ideation Auditory hallucinations Blunted affect	<2
Buonaguro <i>et al</i> (2014) ¹¹	20	Female	Persecutory delusions Blunted affect Mild cognitive deficits	9
Zincir <i>et al</i> (2014) ¹²	28	Female	Persecutory delusions Auditory hallucinations Blunted affect Borderline intelligence	2
Rohanachandra <i>et al</i> (2016) ¹³	11	Female	Grandiose delusions Deteriorating school performance	2
Sinha <i>et al</i> (2017) ¹⁴	22	Male	Grandiose delusions Auditory hallucinations Borderline intelligence Moderate impairment in memory	3

with our patient, as Dandy-Walker variant syndrome has been widely recognised as a congenital neurodevelopment condition,¹⁶ not an iatrogenic neurodegenerative one. On the other hand, there are also studies pointing to cerebellar dysfunction in schizophrenia,¹⁷ but again, our patient's psychosis probably never met the full clinical criteria for a schizophrenia diagnosis. Cognitive and emotional disorder symptoms may accompany cerebellar diseases or be their principal clinical presentation (as happened with our patient), and this has significance for the diagnosis and management of patients with cerebellar dysfunction.¹⁸ The patient's delusional symptoms (and cognitive impairment) could have been more easily explained, we believe, by an organic condition (Dandy-Walker variant syndrome) that was easily detectable through a brain scan that should have been done in the first place.

Unfortunately, we still see many patients being diagnosed with schizophrenia without performing a single brain scan. Our case report highlights the importance of neuroimaging for brain lesion exclusion in every psychotic patient. We truly believe no clinician should assume the diagnosis of schizophrenia before neurological lesion exclusion. Only this practice routine may help us avoid an incorrect diagnosis, pernicious neuroleptic treatment and its nefarious consequences.

Contributors JGM is the sole author of the manuscript.

Funding The authors have not declared a specific grant for this research from any funding agency in the public, commercial or not-for-profit sectors.

Competing interests None declared.

Patient consent for publication Obtained.

Provenance and peer review Not commissioned; externally peer reviewed.

Open access This is an Open Access article distributed in accordance with the Creative Commons Attribution Non Commercial (CC BY-NC 4.0) license, which permits others to distribute, remix, adapt, build upon this work non-commercially, and license their derivative works on different terms, provided the original work is properly cited and the use is non-commercial. See: <http://creativecommons.org/licenses/by-nc/4.0>



João Gama Marques graduated from the medical school at Faculdade de Medicina da Universidade de Lisboa, Lisbon (2006), where he has also been teaching psychiatry for ten years (2009). He received a European Federation of Psychiatric Trainees' scholarship in London (2012) and finished his residency in adult psychiatry at Hospital Júlio de Matos, Centro Hospitalar Psiquiátrico de Lisboa, Lisbon (2013). He completed his neuroscience post-graduation at Faculdade de Medicina da Universidade de Lisboa, Lisbon (2014) and was awarded with a Japanese Society of Psychiatry and Neurology's fellowship in Tokyo (2016) and a European College of Neuropsychopharmacology's scholarship in Oxford (2016). More recently he received his masters in psychopharmacology from the Neuroscience Educational Institute in Carlsbad (2018). His main interest had been focused on clinical work, research and teaching in the schizophrenia spectrum disorders, but he is also interested in rare neuropsychiatric syndromes with schizophrenia-like psychotic features.

REFERENCES

- Dandy WE, Blackfan KD. Internal hydrocephalus: an experimental, clinical and pathological study. *Am J Dis Child* 1914;8:406–82.
- Taggart JK. Congenital atresia of the foramina of Luschka and Magendie. *Arch Neurol Psychiatry* 1942;48:583–612.
- Benda CE. The Dandy-Walker syndrome or the so-called atresia of the foramen Magendie. *J Neuropathol Exp Neurol* 1954;13:14–29.
- Correa GG, Amaral LF, Vedolin LM. Neuroimaging of Dandy-Walker malformation: new concepts. *Top Magn Reson Imaging* 2011;22:303–12.
- Barkovich AJ, Kjos BO, Norman D, et al. Revised classification of posterior fossa cysts and cystlike malformations based on the results of multiplanar MR imaging. *AJR Am J Roentgenol* 1989;153:1289–300.
- Bodranghien F, Bastian A, Casali C, et al. Consensus paper: revisiting the symptoms and signs of cerebellar syndrome. *Cerebellum* 2016;15:369–91.
- Gan Z, Diao F, Han Z, et al. Psychosis and Dandy-Walker complex: report of four cases. *Gen Hosp Psychiatry* 2012;34:102.e7–102.e11.
- Turner SJ, Poole R, Nicholson MR, et al. Schizophrenia-like psychosis and Dandy-Walker variant. *Schizophr Res* 2001;48:365–7.
- Papazisis G, Mastrogianni A, Karastergiou A. Early-onset schizophrenia and obsessive-compulsive disorder in a young man with Dandy-Walker variant. *Schizophr Res* 2007;93:403–5.
- Ryan M, Grenier E, Castro A, et al. New-onset psychosis associated with Dandy-Walker variant in an adolescent female patient. *J Neuropsychiatry Clin Neurosci* 2012;24:241–6.
- Buonaguro EF, Cimmarosa S, de Bartolomeis A. Dandy-Walker syndrome with psychotic symptoms: a case report. *Riv Psichiatr* 2014;49:100–2.
- Bozkurt Zincir S, Kivilcim Y, İzci F, et al. Schizophrenia-like psychosis and Dandy-Walker variant comorbidity: case report. *Psychiatry Investig* 2014;11:102–4.
- Rohanachandra YM, Dahanayake DMA, Wijetunge S. Dandy-Walker malformation presenting with psychological manifestations. *Case Rep Psychiatry* 2016;2016:1–4.
- Sinha P, Tarwani J, Kumar P, et al. Dandy-Walker variant with schizophrenia: comorbidity or cerebellar cognitive affective syndrome? *Indian J Psychol Med* 2017;39:188–90.
- Ho BC, Andreasen NC, Ziebell S, et al. Long-term antipsychotic treatment and brain volumes: a longitudinal study of first-episode schizophrenia. *Arch Gen Psychiatry* 2011;68:128–37.
- Alam A, Chander BN, Bhatia M. Dandy-Walker variant: prenatal diagnosis by ultrasonography. *Med J Armed Forces India* 2004;60:287–9.
- Yeganeh-Doost P, Gruber O, Falkai P, et al. The role of the cerebellum in schizophrenia: from cognition to molecular pathways. *Clinics* 2011;66:71–7.
- Schmahmann JD. Disorders of the cerebellum: ataxia, dysmetria of thought, and the cerebellar cognitive affective syndrome. *J Neuropsychiatry Clin Neurosci* 2004;16:367–78.